

# *Life Changer; Shreddy Scaly Lesion Forced a Father to Leave Home*

## *Molecular Therapy Revolutionized Disease Outcome*



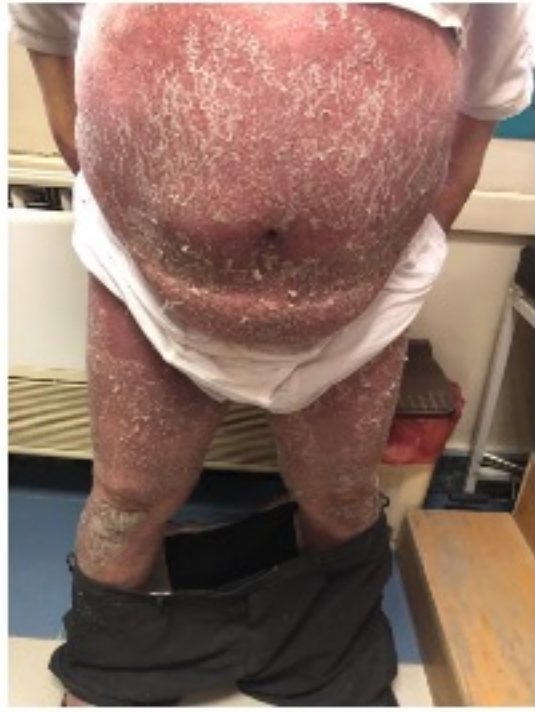

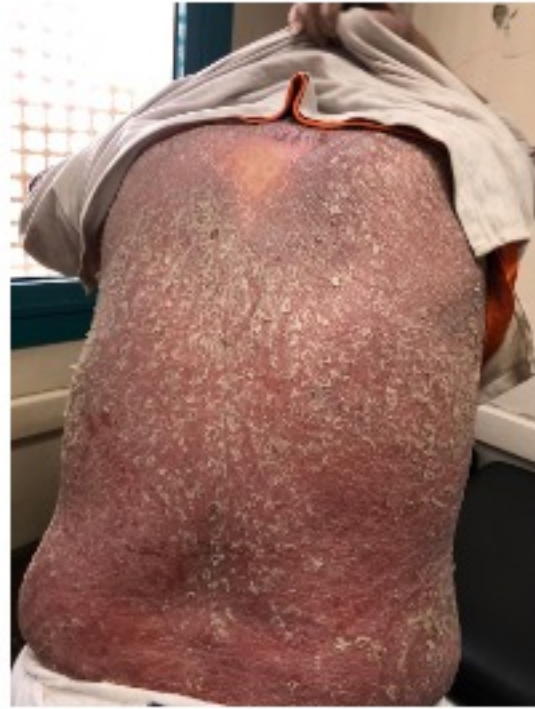

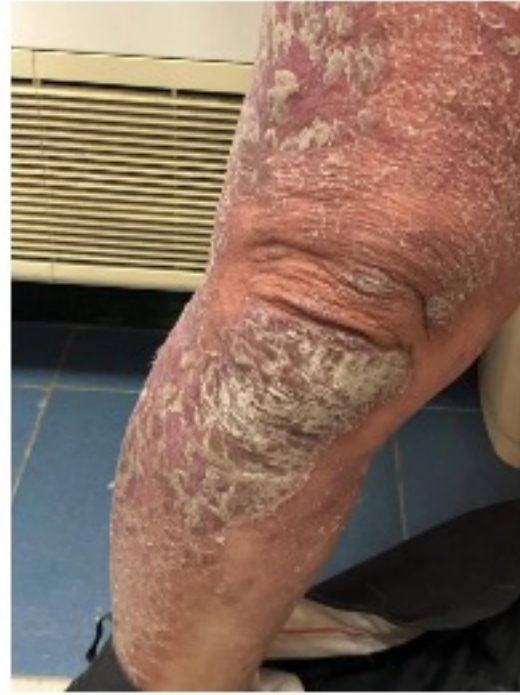

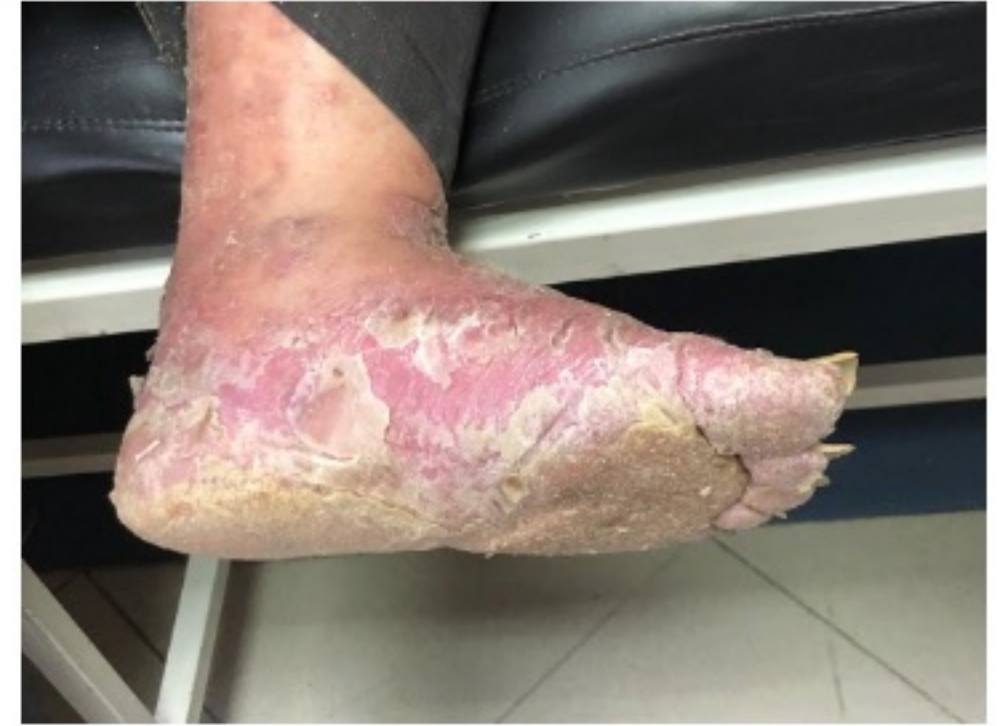

**PsA pt. 61 yrs. old, male, Obese, Diabetic, Smoker.**

**Collagenous Colitis; recurrent severe diarrhea, weight loss and anorexia, Calprotectin 752 ug/mg (50-200). Mildly elevated CRP and ESR.  
Responded to Guselkumab (IL-23 p19 antagonist) 100mg SC per 8 weeks & Methotrexate 25 mg/week SC**

